Oral cavity



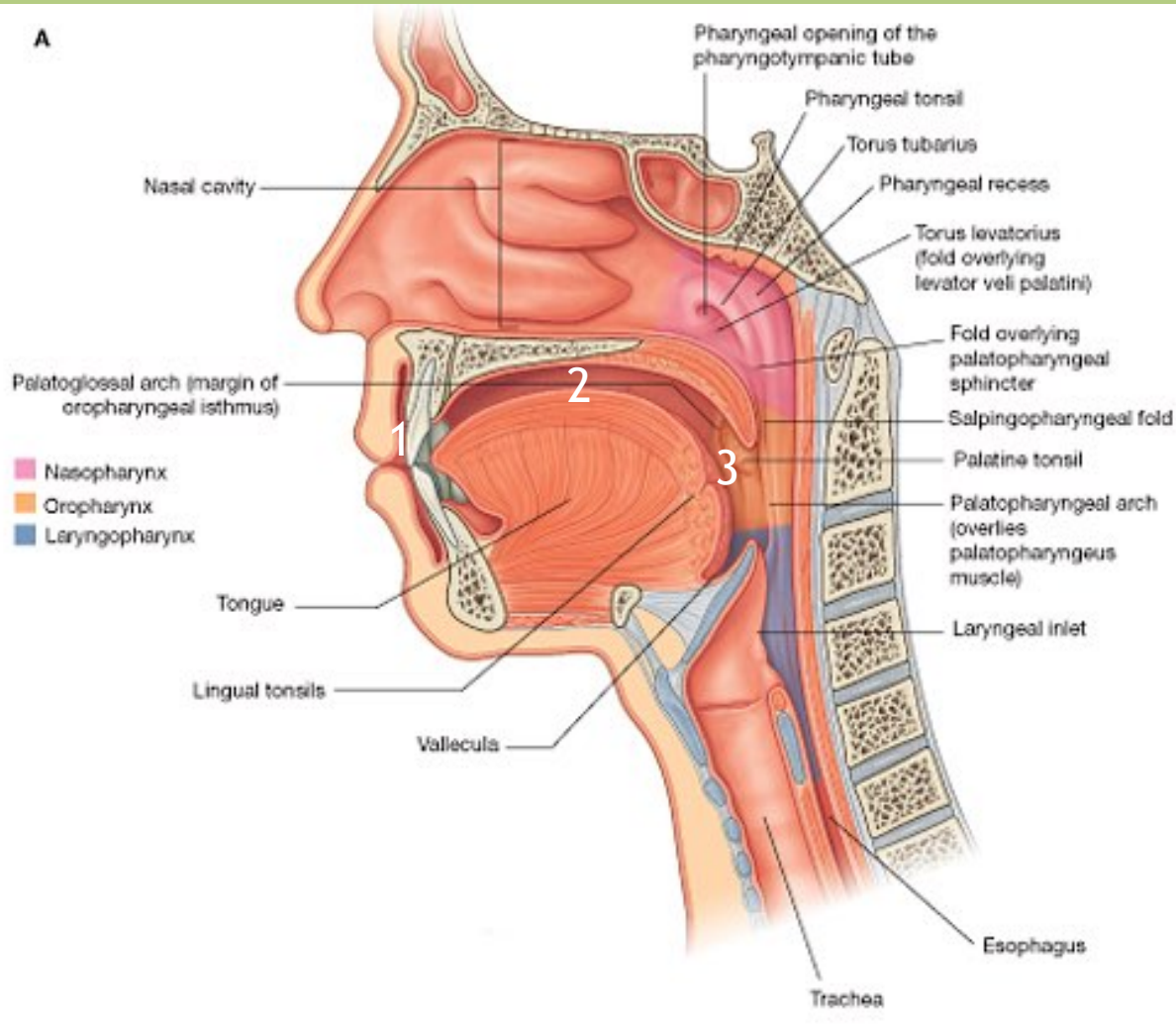

Boundaries:

- Anterior wall: lips
- Superior wall: hard and soft palates
- Inferior wall: mylohyoid muscle
- Lateral wall: cheeks: buccinator muscle and Bichat's fat pad

Parts:

1. vestibule
2. oral cavity proper
3. isthmus of fauces

Vestibule and oral cavity proper



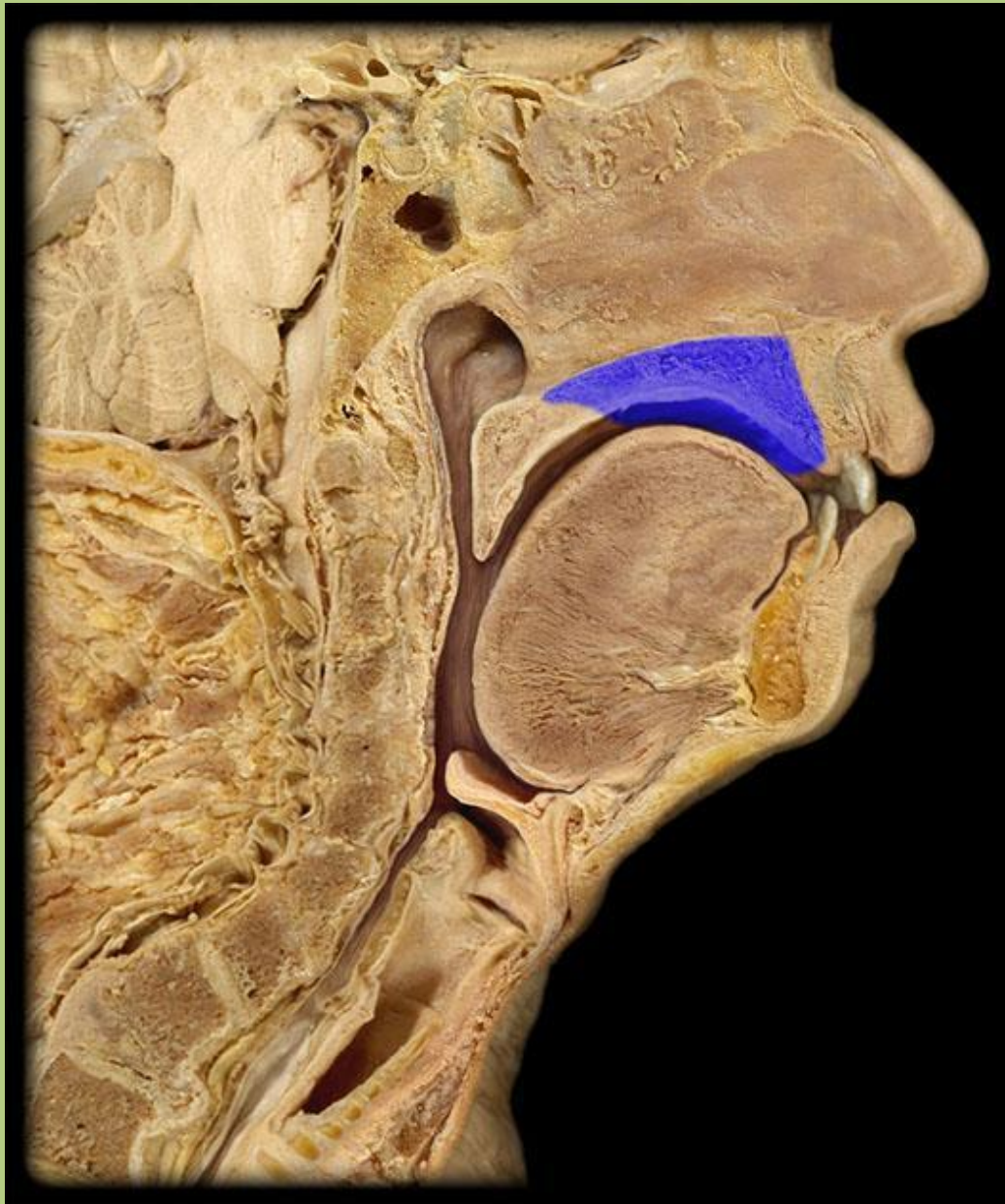

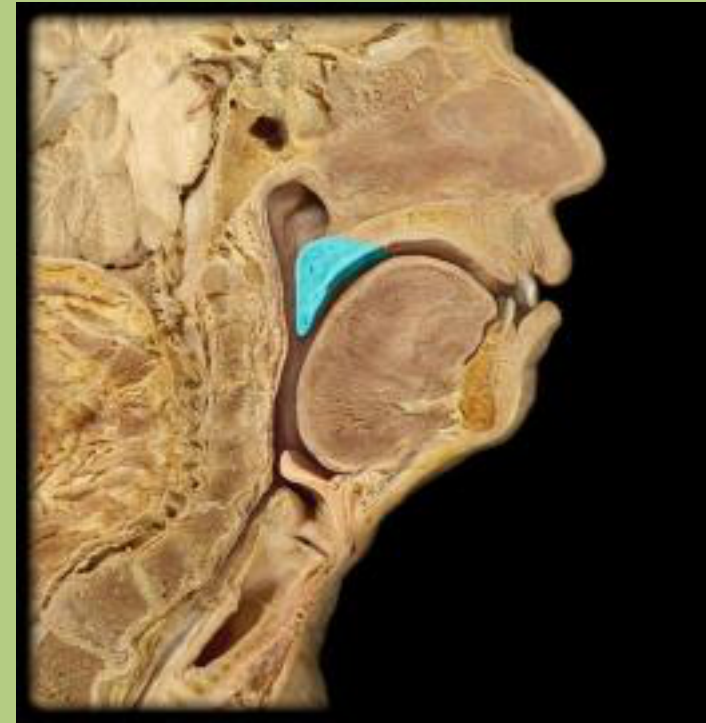

soft palate

hard palate

Isthmus of fauces



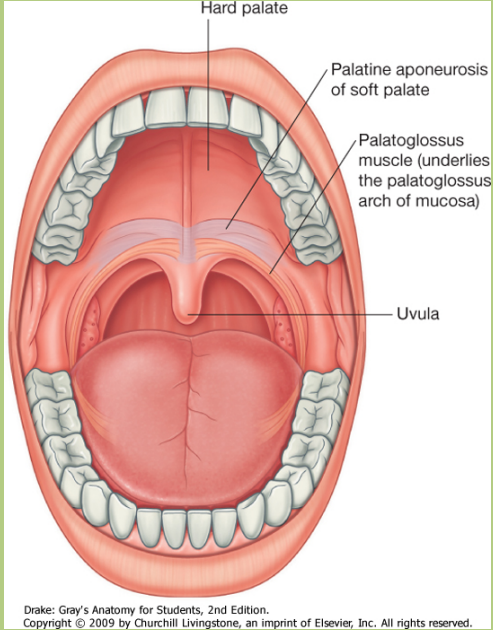

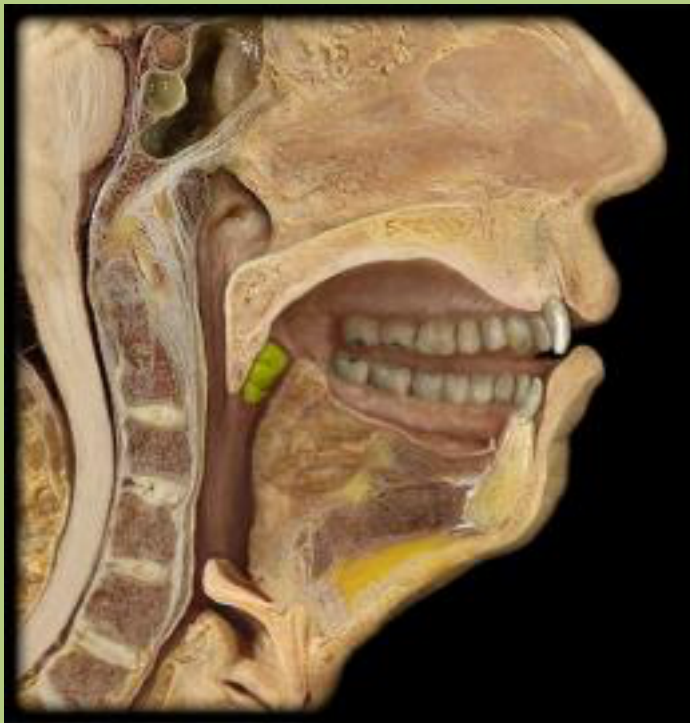

palatine tonsil



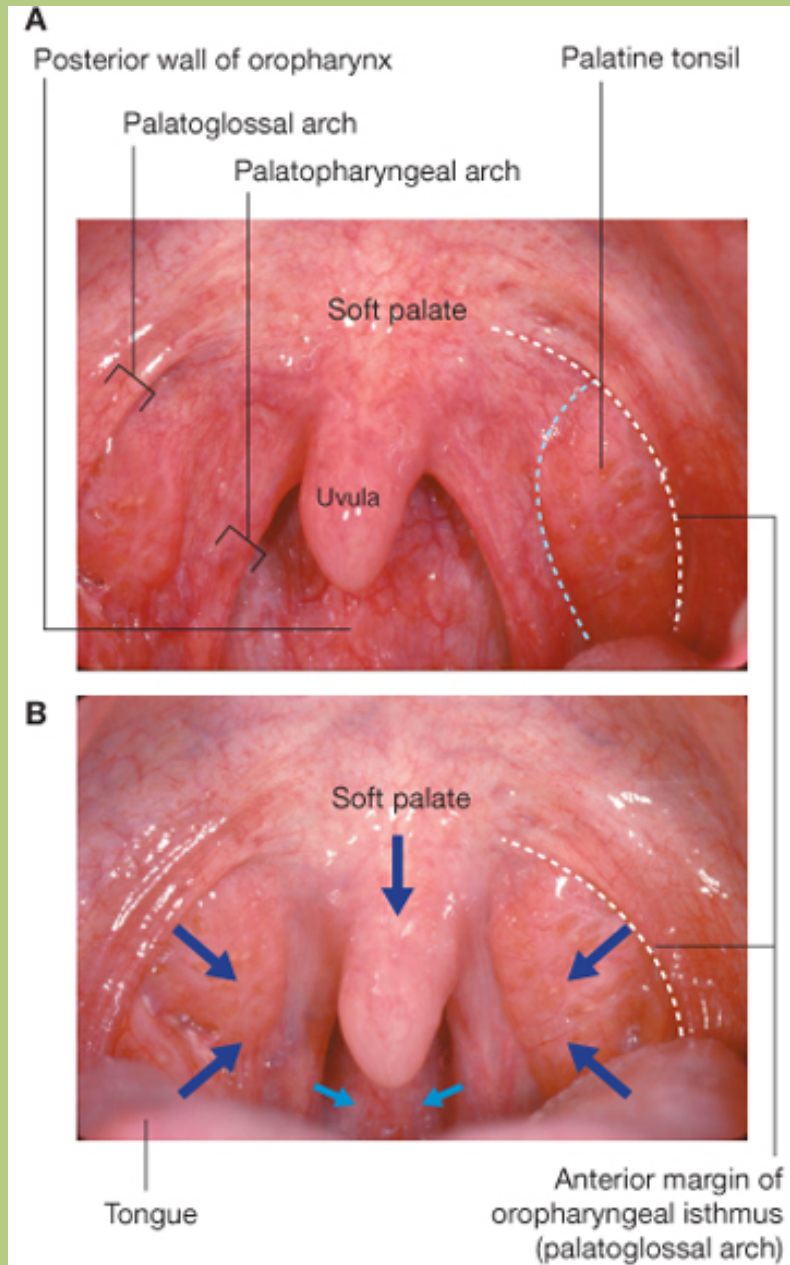

Isthmus of fauces



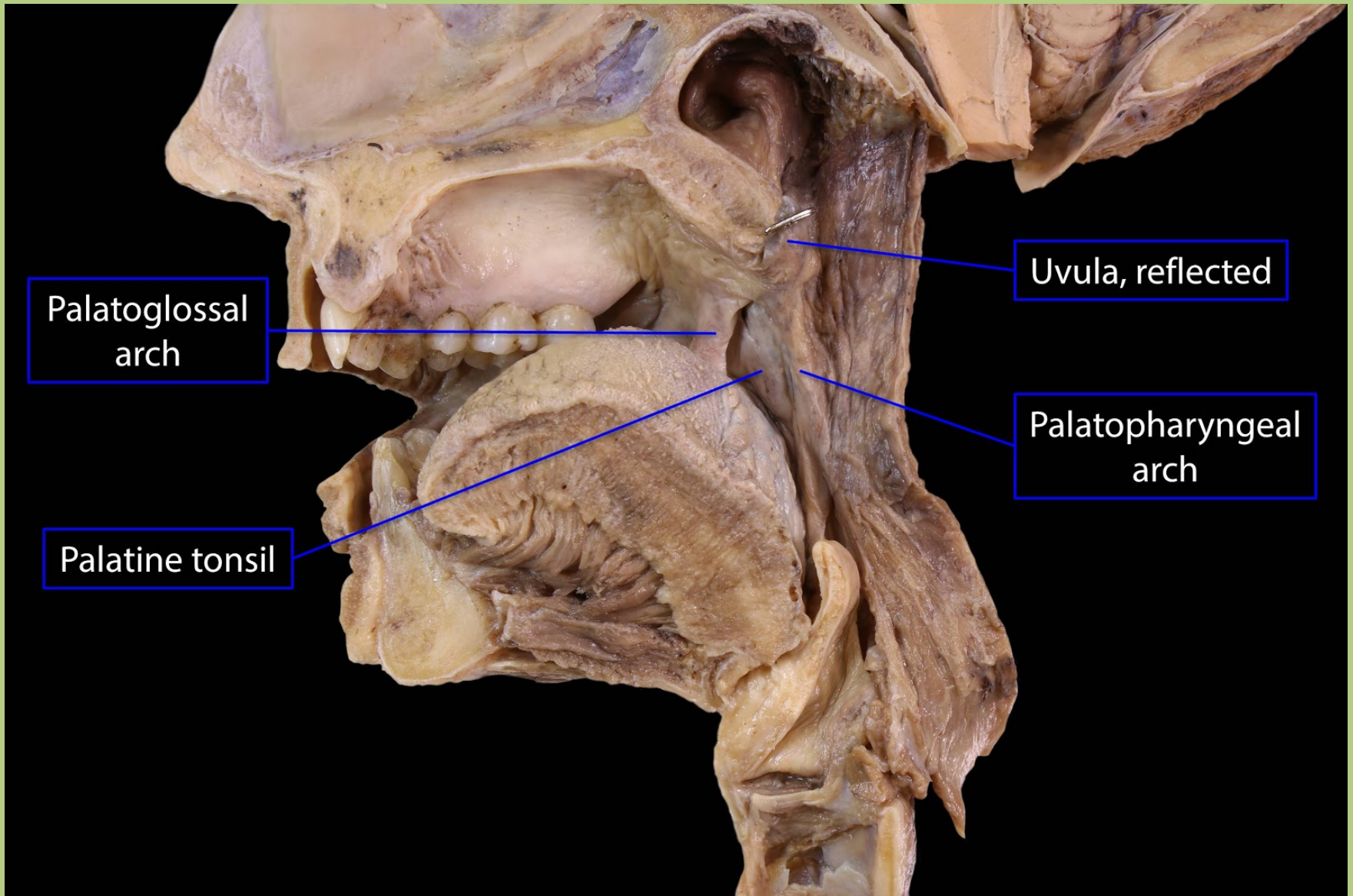

Hemisected head, medial